



**Figure 1 Ulcerated keratotic plaques in 1st session. Histologically-confirmed leishmaniasis**

---



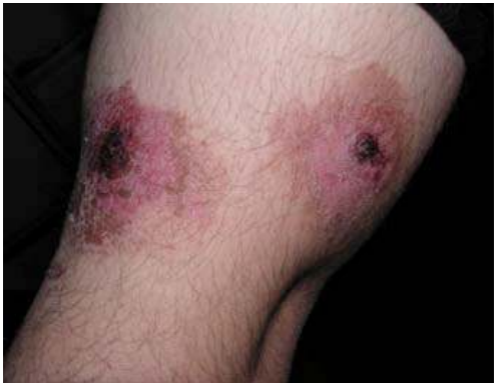

**Figure 2 Ulcerated keratotic plaques in 2nd session. Histologically confirmed eradication of amastigotes from the lesions**

---



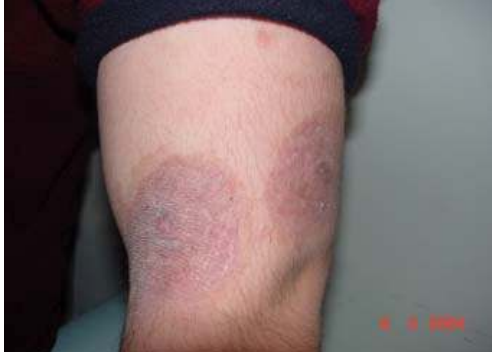

**Figure 3 Ulcerated keratotic plaques in 4th session. Histologically confirmed eradication of amastigotes from the lesions**

---



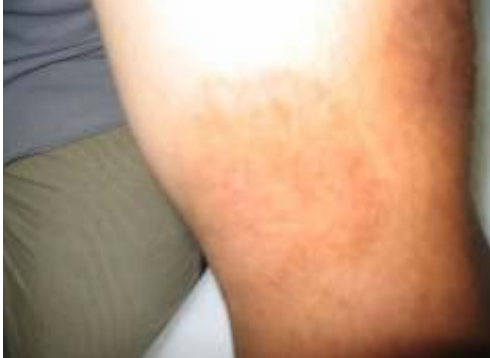

**Figure 4 Four months after the last photodynamic therapy session there was no clinical sign of recurrence**

---