

A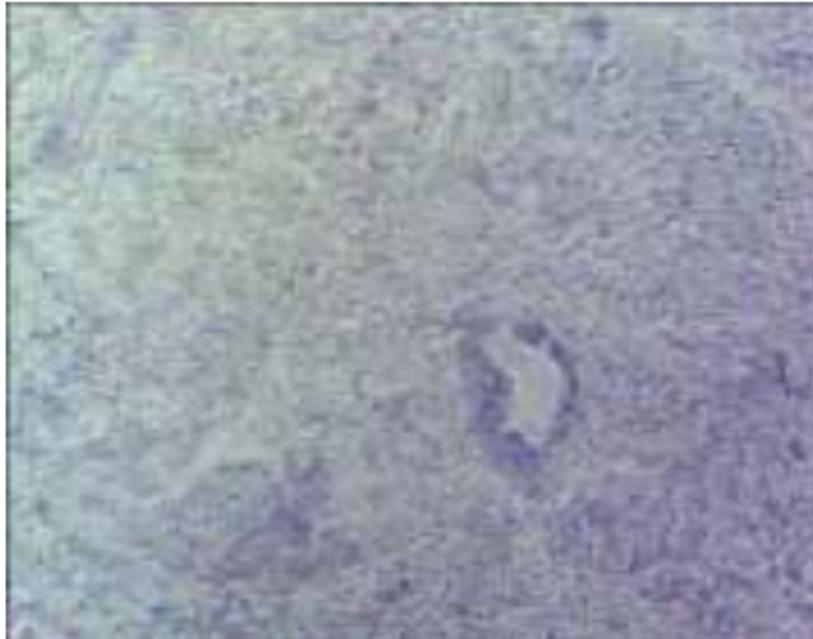 **B**

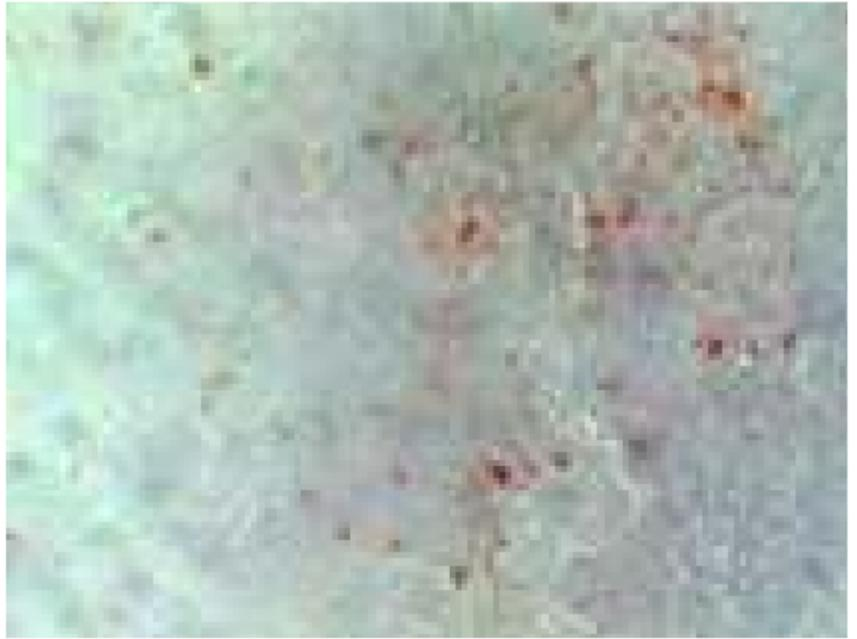

Figure 1 Microscopic appearance of generic HPV-positive *in situ* hybridization red signals in epithelial breast tissues. A = malignant tumour (HPV positive); B = healthy breast (HPV negative)
